SHORT COMMUNICATION

Pituitary Incidentaloma Found on O-(2-18F-Fluoroethyl)-L-Tyrosine PET

Geoffrey M. Currie[1,2], Marko Trifunovic[3], Hosen Kiat[2], Catherine Saunders[3], David Chung[3], Yang-Yi Ong[3], Mark Wilkinson[3], Karin Witte[3], and John Magnussen[2,3]

[1]Faculty of Science, Charles Sturt University, Wagga Wagga, New South Wales, Australia; [2]Australian School of Advanced Medicine, Macquarie University, Sydney, New South Wales, Australia; and [3]Macquarie Medical Imaging, Macquarie University, Sydney, New South Wales, Australia

Although incidental pituitary findings on ^{18}F-FDG PET are uncommon, there are several reports published in the literature. It is believed that this is the first reporting of incidental pituitary disease found on O-(2-^{18}F-fluoroethyl)-L-tyrosine (^{18}F-FET) PET imaging. The case provides valuable insight into pathogenesis, diagnostic tools, and related pathology. The power of ^{18}F-FET in differentiating cerebral metastases and recurrence in patients who had previous surgical and radiation therapy is highlighted, and the incremental benefits over MR imaging and ^{18}F-FDG PET are outlined. The case represents an uncommon finding on MR imaging and ^{18}F-FDG PET and a rare finding on ^{18}F-FET PET.

Key Words: metastatic disease; ^{18}F-FET; PET/CT; adenoma; pituitary

Although the efficacy of glucose analogue imaging is widely reported for imaging in oncology, radiolabeled amino acids have emerged as valuable molecular probes because tumors tend to have high amino acid metabolism. A number of amino acid molecular probes are available to expand the tools available to clinicians. This is particularly relevant in the evaluation of brain tumors.

CASE REPORT

A 54-y-old woman with breast cancer was treated with chemotherapy, radiation therapy, and mastectomy and underwent craniotomy to remove a metastatic tumor. The patient subsequently developed widespread metastatic disease in the skeletal system requiring further chemotherapy. At follow-up, cerebral metastases in the right parietal lobe were noted and treated with γ-knife therapy. The patient first presented to us for imaging to investigate dizziness and seizures 12 mo after the γ-knife surgery.

MR imaging indicated that there was an enhancing mass within the inferior aspect of the right parietal lobe, posterior to the superior aspect of the right insular cortex (Fig. 1). This mass measured approximately 1.8 cm in maximum diameter, and there was extensive surrounding edema extending into the right frontal and parietal lobes, with associated sulcal effacement. The lesion had been measured at 9 mm in diameter on previous studies. The patient was referred for an ^{18}F-FDG PET/CT scan to evaluate for residual disease, recurrence, and progression.

PET/CT was performed after a 6-h fast (blood glucose concentration, 4.6 mmol/L), intravenous administration of 265 MBq of ^{18}F-FDG, and a 50-min uptake period. Whole-body imaging was performed from the vertex of the skull to below the knees using a Discovery time-of-flight PET/64-slice CT scanner (GE Healthcare). Diagnostic-quality, contrast-enhanced CT was performed through the brain, chest, abdomen, and pelvis, with low-dose CT imaging performed elsewhere for attenuation correction and lesion localization. Water was used as an oral contrast agent to assist in bowel distension. Multiplanar and volume reconstruction was generated, as well as fusion imaging.

Widespread metastatic disease was seen in the thoracic spine and ribs. The lesion of interest in the right parietal lobe had a peripheral rim of prominent contrast enhancement and considerable surrounding edema; the peripheral enhancing rim had only mild-grade ^{18}F-FDG uptake with a maximum standardized uptake value (SUV_{max}) of 10.2 (Fig. 2). The findings were considered consistent with viable tumor. No uptake was present in the areas of edema seen extending into the adjacent frontal lobe and parietal lobe on MR imaging. There was reduced uptake in the gray matter superficial to the focal lesion, consistent with previous radiotherapy or related deafferentation. An occipital prosthesis was also noted consistent with previous craniotomy. The ^{18}F-FDG PET study also demonstrated intense uniform tracer accumulation in the pituitary (Fig. 2). Pituitary adenomas are a common (4%–20% of brain studies) incidental finding on CT and
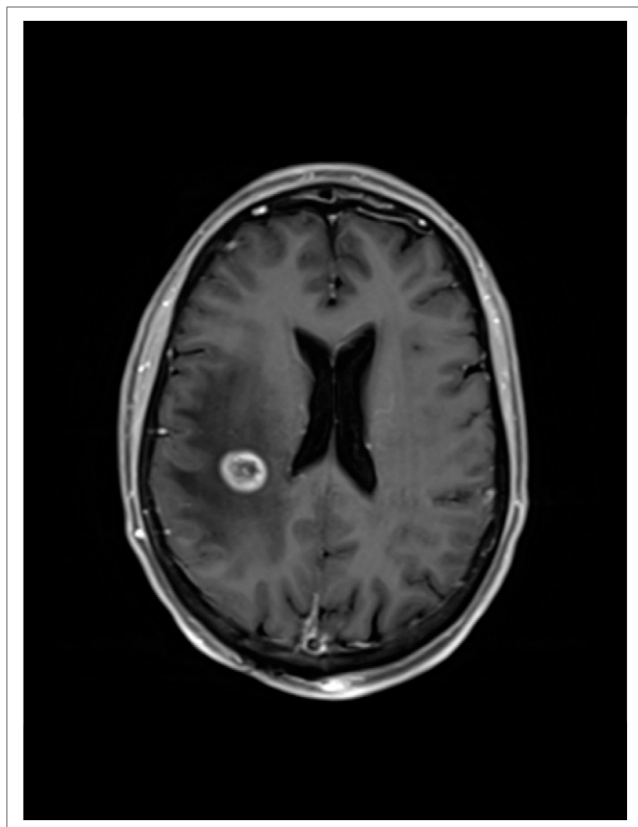

FIGURE 1. Axial T1-weighted fat-saturation post-gadolinium MR image highlighting enhancing mass.

MR imaging (1,2) but uncommon on ^{18}F-FDG PET (0.8%). When pituitary is incidentally noted on ^{18}F-FDG PET, adenoma is the confirmed pathology 90% of the time (3).

PET/CT imaging with O-(2-^{18}F-fluoroethyl)-L-tyrosine (^{18}F-FET) was recommended to further evaluate the right parietal lobe lesion. ^{18}F-FET has shown superiority over ^{18}F-FDG in differentiating tumor from inflammatory tissue (4), particularly in patients who had previous surgery or radiation therapy.

Cerebral PET imaging was performed after intravenous administration of 256 MBq of ^{18}F-FET and a 30-min uptake period in a quiet, dark room. Low-dose CT was acquired for attenuation correction and lesion localization. Moderate ^{18}F-FET accumulation was noted in the inferomedial aspect of [**Fig**. 3] the rim-enhancing right parietal lesion (SUV$_{max}$, 3.0) (Fig.

3). The mass in the right parietal lobe had central photopenia in keeping with central necrosis. Low-grade uptake was seen elsewhere in the rim of the right parietal lesion. Faint ^{18}F-FET uptake diffusely present throughout the gray matter was thought to be secondary to previous radiation therapy. There was also moderate to intense focal ^{18}F-FET accumulation in the pituitary (SUV$_{max}$, 5.8) (Fig. 3). Although moderate physiologic uptake has been reported in the normal pituitary with other amino acid PET tracers (e.g., ^{11}C-methionine), the intensity of accumulation on this study warrants exclusion of an underlying pituitary adenoma or pituitary metastasis. Indeed, based on methionine kinetics, one expects a decline in pituitary accumulation of the tracer from 15 to 30 min after intravenous injection and beyond (5). An absence of this trend is a reliable marker for disease (over normal biodistribution) (5).

Axial and sagittal T1-weighted, axial T2-weighted, coronal fluid-attenuated inversion recovery, coronal gradient-recalled echo, axial diffusion-weighted, and postcontrast axial T1 sequences were performed with MR imaging through the whole brain. Coronal and sagittal T1-weighted, coronal T2-weighted, and postcontrast coronal and sagittal T1-weighted sequences were performed through the pituitary fossa. Enlargement of the pituitary gland was noted, measuring up to 1.5 cm in mediolateral dimension and almost 1 cm in coronal dimension (Figs. 3 and 4). There was mild superior [**Fig**. 4] surface convexity without suprasellar extension or impingement on the optic nerves or optic chiasm. The T2-weighted coronal sequence demonstrated early lateral encroachment into the cavernous part of the internal carotid artery bilaterally. The infundibulum was deviated just to the right of midline. After intravenous contrast administration, there was relatively heterogeneous enhancement of pituitary tissue. Cavernous carotid flow voids were within normal limits.

Relatively diffuse enlargement of the pituitary gland in a patient with this history may represent metastatic disease in the pituitary; however, skull base CT findings were inconsistent with typical bony destruction associated with pituitary fossa metastasis, and the sella floor cortex appeared intact. A rapidly developing macroadenoma was thought a more likely possibility on CT criteria. Because of the patient's poor prognosis, a biopsy of the pituitary gland was not considered. Unfortunately, the patient passed away without further follow-up or autopsy.

FIGURE 2. ^{18}F-FDG PET scan (left) demonstrating mild ^{18}F-FDG avidity (arrow) in parietal lesion noted on CT (center). PET/CT image coregistration (not shown) revealed no uptake in areas of edema on CT and MR imaging, with subtly increased ^{18}F-FDG accumulation corresponding to described lesion. ^{18}F-FDG accumulation in pituitary (right) on PET confirms that activity is localized to pituitary.
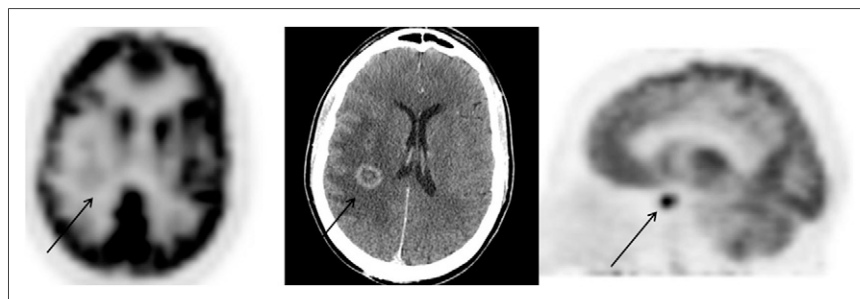

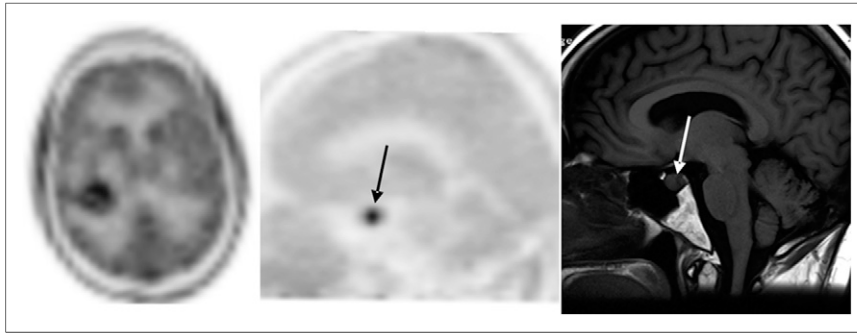

FIGURE 3. ^{18}F-FET PET scan (left) showing enhanced tracer localization in parietal lesion noted on MR imaging and ^{18}F-FDG PET (not shown). Sagittal slices through pituitary demonstrate moderate to intense ^{18}F-FET accumulation (arrow) in pituitary (center) on PET and enlarged pituitary on MR imaging (right).

DISCUSSION

Radiolabeled amino acids have been used widely in molecular imaging and have been found to be of particular benefit in the assessment of brain tumors because of their high amino acid metabolism (4). Historically, PET imaging has been undertaken with [methyl-^{11}C]-L-methionine (^{11}C-MET), but this tracer is limited by the short half-life (20 min) of [11]C (4,6). The move to ^{18}F-FET capitalizes on the longer half-life (110 min) and lack of requirement for an onsite cyclotron. ^{18}F-FET uptake is mediated by both sodium-independent and sodium-dependent transport systems (4). As an artificial amino acid, ^{18}F-FET is not incorporated into proteins themselves (unlike ^{11}C-MET) (7–9). The biochemistry is complex; however, amino acid transport systems are typically either sodium-dependent or sodium-independent (10). Of the various sodium-dependent systems, system A is upregulated in some types of cancer such as hepatocellular carcinoma (10,11). For the various sodium-independent systems, system L is upregulated for aromatic and branch-chain amino acids in some types of cancer such as brain tumors (10). The short half-lives of PET tracers are prohibitive of imaging protein synthesis, anabolic processes, or catabolic processes, and thus, both ^{11}C-MET and ^{18}F-FET represent an evaluation of amino acid transport (10). Consequently, tumor uptake tends to be similar for both amino acids and analogs thereof. Amino acid analogs in PET tend to be L-tyrosine in nature, including ^{18}F-FET. Both L and A amino acid upregulation occurs independently of vascular permeability, phase of the cell cycle, and integrity of the blood–brain barrier (11).

When compared with ^{11}C-MET and ^{18}F-FDG, ^{18}F-FET demonstrates much lower uptake in nonneoplastic cells, including inflammatory cells (6,12). This characteristic makes ^{18}F-FET particularly useful in differentiating tumor from posttherapy inflammation and scarring (7,13). Moreover, unlike ^{18}F-FDG, which suffers from confounding from high tracer uptake in normal surrounding brain tissue, ^{18}F-FET demonstrates good contrast in both high-grade and low-grade tumors (6,7,14). Like the patient in this case study, there is a growing demand for ^{18}F-FET imaging because improved therapies mean patients live long enough to first develop brain metastases and secondly be treated for recurrent ones (6,15). Although MR imaging is the preferred modality for assessment of brain metastases, differentiating recurrence from radiation necrosis after therapy can be problematic (6). PET imaging with ^{18}F-FDG has been reported to have variable accuracy for this indication in different studies (6). This limitation is highlighted by a study that reported that ^{18}F-FDG PET after γ-knife therapy could not differentiate viable brain from radiation necrosis (16). Indeed, this limitation is the premise of dual-phase ^{18}F-FDG imaging. Clearly, dual-phase imaging presents several barriers (e.g., time, dose, and decay) that have led to the emergence of ^{18}F-FET in clinical practice as a problem-solving tracer.

^{18}F-FET has been used to differentiate pituitary metastases from more benign pathology (1). When sequential MR imaging has demonstrated regression, stable disease without growth, or slow continuous growth of incidental brain findings, the ^{18}F-FET study has always been negative. Sudden or rapid growth of incidental brain findings on MR imaging, on the other hand, has always been associated with positive findings on ^{18}F-FET PET. Moreover, no patient with diffuse, positive ^{18}F-FET PET findings has been shown to have
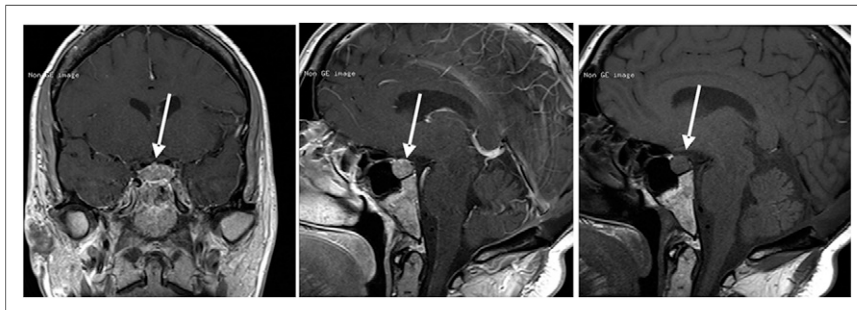

FIGURE 4. MR imaging slices after (left [coronal view] and center [sagittal view]) and before (right) gadolinium administration showing enlargement and enhancement of pituitary.

a benign disease course, whereas diffuse growth on MR imaging in the presence of positive ^{18}F-FET PET findings has been strongly predictive of a malignant course. These observations are consistent with our patient's having breast cancer metastases in the pituitary rather than adenoma.

Pituitary adenomas are a common (4%–20% of brain studies) incidental finding on CT and MR imaging (1,2). A large study of 13,145 consecutive subjects undergoing ^{18}F-FDG PET revealed a 0.8% incidence of incidental pituitary neoplasia, with 90% of those with a confirmed tumor type having adenoma (3). These results differed substantially from a similar study of 40,967 subjects undergoing ^{18}F-FDG PET, with only 0.07% showing incidental pituitary findings (2). Although these observations have little bearing on this case, they do highlight how uncommon incidental findings in the pituitary are on ^{18}F-FDG PET studies. Nonetheless, the differences in actual incidence may reflect differences in the criteria used and variations in the cross-section of cancer patients included in the studies, with a higher incidence expected when a greater number of cancers known to more commonly metastasize to the pituitary (e.g., breast and lung) are included.

Pituitary metastases, first described in 1857 (15), are a rare complication generally associated with advanced disease in cancer patients (15,17,18). The literature is mixed; however, on the basis of autopsy, it is generally reported that 1%–3.6% of cancer patients have pituitary metastases (17,19,20). Pituitary metastases represent only 1% of all pituitary lesions, but the percentage of all brain metastases represented by pituitary metastases has been reported to be as high as 28% (15,18). In women, breast cancer is the most common tumor to metastasize to the pituitary, and for men it is lung cancer (15,17,20,21), with 20%–30% of pituitary metastases linked to breast cancer and 30%–50% to lung cancer (18). A large series of 380 cases showed that 40% of metastatic pituitary disease arose from breast cancer and 24% from lung cancer (15). For breast cancer, it is thought that the hormone-rich pituitary gland offers favorable conditions for metastatic disease (enhanced proliferation), resulting in pituitary metastases in as many as 29% of breast cancer patients (15,22–26). Pituitary metastases are more common in the posterior lobe than in the anterior lobe (85% vs. 15%) (15,17), because there is direct hematogenous spread to the posterior lobe via hypophyseal arteries whereas the anterior lobe is supplied via a portal supply (no arterial supply) (15). Pituitary metastasis has several recognized pathways, including direct hematogenous spread (posterior lobe), secondary spread via portal vessels from metastases in other structures, extension of local metastases in the skull base, spread through the meninges, and contiguous spread (from posterior to anterior lobes) (15).

In this case, known breast cancer with cerebral metastases and widespread skeletal metastases raised the possibility of hematogenous spread to the posterior lobe with contiguous spread into the anterior pituitary.

Pituitary metastases are associated with symptoms in 2.5%–18.2% of patients at the time of detection by various imaging techniques (15,18). That is, either the symptoms are clinically silent, or end-stage cancer status does not afford sufficient time for symptoms to evolve, or the symptoms are diluted in the morbidity of cancer treatment and survival (15). Diabetes insipidus and its associated symptoms are the most common clinical manifestation associated with pituitary metastases, evident in 45%–70% of patients. In contrast, diabetes insipidus is rare (1%) in pituitary adenoma (15,18,20,27). Although not definitive, the lack of a history of diabetes insipidus in our patient points to a diagnosis of pituitary adenoma.

Antemortem differentiation of pituitary adenoma from metastases is difficult (15,17). CT and MR imaging are generally not specific (15,18,28), and a definitive diagnosis based on histologic evaluation (29) may be undesirable. Although pituitary metastases can mimic benign and malignant sellar lesions, pituitary adenoma is the notable differential (15). Nonetheless, the presence of coexisting brain metastases is a strong indicator that an incidental pituitary lesion is also metastatic, although only 17% of pituitary metastases have coexisting brain metastases (15). The key relationship, however, is that in a patient such as ours, with a history of previous and recurrent brain metastases, an incidental finding of pituitary disease is consistent with metastatic disease (over adenoma). However, pituitary metastases and adenoma can histologically coexist (15).

The treatment of metastatic pituitary disease is generally palliative but may vary depending on the patient's symptoms and is, therefore, related to symptom relief rather than survival (17,20). In all patients, prognosis is poor, with a life expectancy of a few months after diagnosis (15,20) and mean survival on the order of 6–7 mo (15,30). The rapid decline to mortality in this patient after discovery of pituitary disease is consistent with the course of metastatic disease.

CONCLUSION

Although incidental observation of ^{18}F-FDG accumulation in the pituitary is not unique, the incidental reporting of pituitary accumulation on ^{18}F-FET is, to our knowledge, a first in the literature. This case provides insight into the potential benefits of ^{18}F-FET over both ^{18}F-FDG and anatomic imaging in the assessment of suspected disease recurrence after brain metastases. Although the circumstances in our case were prohibitive of confirmatory investigation with biopsy or autopsy, imaging series provided valuable data to support a high likelihood of pituitary metastases. The history of breast cancer with known widespread metastatic spread to the skeleton, known brain metastases with recurrence after treatment, an incremental increase in ^{18}F-FET localization compared with ^{18}F-FDG, and rapid growth on MR imaging represent findings suggestive of pituitary metastases. The case represents an uncommon finding on MR imaging and on ^{18}F-FDG PET and a rare finding on ^{18}F-FET PET.

DISCLOSURE

REFERENCES

1. Floeth FW, Sabel M, Stoffels G, et al. Prognostic value of ^{18}F-fluoroethyl-L-tyrosine PET and MRI in small nonspecific incidental brain lesions. *J Nucl Med.* 2008;49:730–737.

2. Jeong SY, Lee SW, Lee HJ, et al. Incidental pituitary uptake on whole-body ^{18}F-FDG PET/CT: a multicentre study. *Eur J Nucl Med Mol Imaging.* 2010;37:2334–2343.

3. Hyun SH, Choi JY, Lee KH, Choe YS, Kim BT. Incidental focal ^{18}F-FDG uptake in the pituitary gland: clinical significance and differential diagnostic criteria. *J Nucl Med.* 2011;52:547–550.

4. Pauleit D, Zimmerman A, Stoffels G, et al. ^{18}F-FET PET compared with ^{18}F-FDG PET and CT in patients with head and neck cancer. *J Nucl Med.* 2006;47:256–261.

5. Aki T, Nakayama N, Yonezawa S, et al. Evaluation of brain tumors using dynamic ^{11}C-methionine-PET. *J Neurooncol.* 2012;109:115–122.

6. Galldiks N, Stoffels G, Filss C, et al. Role of *O*-(2-^{18}F-fluoroethyl)-L-tyrosine PET for differentiation of local recurrent brain metastasis from radiation necrosis. *J Nucl Med.* 2012;53:1367–1374.

7. Dunet V, Rossier C, Buck A, Stupp R, Prior J. Performance of ^{18}F-fluoro-ethyl-tyrosine (^{18}F-FET) PET for the differential diagnosis of primary brain tumor: a systematic review and metaanalysis. *J Nucl Med.* 2012;53:207–214.

8. Heiss P, Mayer S, Herz M, Wester HJ, Schwaiger M, Senekowitsch-Schmidtke R. Investigation of transport mechanism and uptake kinetics of *O*-(2-[^{18}F]fluoroethyl)-L-tyrosine in vitro and in vivo. *J Nucl Med.* 1999;40:1367–1373.

9. Wester HJ, Herz M, Weber W, et al. Synthesis and radiopharmacology of *O*-(2-[^{18}F]fluoroethyl)-L-tyrosine for tumor imaging. *J Nucl Med.* 1999;40:205–212.

10. Plathow C, Weber W. Tumor cell metabolism imaging. *J Nucl Med.* 2008;49 (suppl):43S–63S.

11. Chen W. Clinical applications of PET in brain tumors. *J Nucl Med.* 2007;48:1468–1481.

12. Pauleit D, Stoffels G, Schaden W, et al. PET with O-(2-^{18}F-fluoroethyl)-L-tyrosine in peripheral tumors: first clinical results. *J Nucl Med.* 2005;46:411–416.

13. Spaeth N, Wyss MT, Weber B, et al. Uptake of ^{18}F-fluorocholine, ^{18}F-fluoroethyl-L-tyrosine, and ^{18}F-FDG in acute cerebral radiation injury in the rat: implications for separation of radiation necrosis from tumor recurrence. *J Nucl Med.* 2004;45:1931–1938.

14. Weber WA, Wester HJ, Grosu AL, et al. *O*-(2-[^{18}F]fluoroethyl)-L-tyrosine and L-[methyl-^{11}C]methionine uptake in brain tumours: initial results of a comparative study. *Eur J Nucl Med.* 2000;27:542–549.

15. Komninos J, Vlassopoulou V, Protopapa D, et al. Tumors metastatic to the pituitary gland: case report and literature review. *J Clin Endocrinol Metab.* 2004;89:574–580.

16. Belohlávek O, Simonova G, Kantorova I, Novotny J Jr, Liscak R. Brain metastases after stereotactic radiosurgery using the Leksell gamma knife: can FDG PET help to differentiate radionecrosis from tumour progression? *Eur J Nucl Med Mol Imaging.* 2003;30:96–100.

17. Ratti M, Passalacqua R, Poli R, et al. Pituitary gland metastasis from rectal cancer: report of a case and literature review. *Springerplus.* 2013;162:467.

18. Spinelli GP, Russo G, Miele E, et al. Breast cancer metastatic to the pituitary gland: a case report. *World J Surg Oncol.* 2012;10:137.

19. McCormick PC, Post KD, Kandji AD, Hayes A. Metastatic carcinoma to the pituitary gland. *Br J Neurosurg.* 1989;3:71–79.

20. Kim YH, Lee B, Lee K, Cho J. A case of pituitary metastases from breast cancer that presented as left visual disturbance. *J Korean Neurosurg Soc.* 2012;51:94–97.

21. Fassett DR, Couldwell WT. Metastases to the pituitary gland. *Neurosurg Focus.* 2004;16:E8.

22. Abrams HL, Spiro R, Goldstein N. Metastases in carcinoma: analysis of 1000 autopsied cases. *Cancer.* 1950;3:74–85.

23. Gurling KJ, Scott GB, Baron DN. Metastases in pituitary tissue removed at hypophysectomy in women with mammary carcinoma. *Br J Cancer.* 1957;11:519–522.

24. Marin F, Kovacs KT, Scheithauer BW, Young WF. The pituitary gland in patients with breast carcinoma: a histologic and immunocytochemical study of 125 cases. *Mayo Clin Proc.* 1992;67:949–956.

25. Roessmann U, Kaufman B, Friede RL. Metastatic lesions in the sella turcica and pituitary gland. *Cancer.* 1970;25:478–480.

26. Teears RJ, Silverman EM. Clinicopathologic review of 88 cases of carcinoma metastatic to the pituitary gland. *Cancer.* 1975;36:216–220.

27. Sioutos P, Yen V, Arbit E. Pituitary gland metastases. *Ann Surg Oncol.* 1996;3:94–99.

28. Schubiger O, Haller D. Metastases to the pituitary–hypothalamic axis: an MR study of 7 symptomatic patients. *Neuroradiology.* 1992;34:131–134.

29. Go PH, Klaassen Z, Meadows MC, Chamberlain RS. Gastrointestinal cancer and brain metastasis: a rare and ominous sign. *Cancer.* 2011;117:3630–3640.

30. Morita A, Meyer FB, Laws ER Jr. Symptomatic pituitary metastases. *J Neurosurg.* 1998;89:69–73.