Thallium-201 Myocardial Imaging: Comparison of the High Sensitivity and High Resolution Collimators

Gordon E. Wynant

Harrisburg Hospital, Harrisburg, Pennsylvania

Thallium-201 myocardial images of 20 patients undergoing treadmill exercise were evaluated as to the ability of the high sensitivity collimator (HSC) to reveal perfusion defects compared to images obtained using the high resolution collimator (HRC). We acquired 200,000 count images in the anterior, 45° left anterior oblique, and left lateral projections. Average acquisition times were: HSC 3.41 min. and HRC 6.08 min. Fifteen patients who had clearly visible perfusion defects using the HRC showed degraded definition or appreciable loss of definition of the same defects when using the HSC. Thallium-201 myocardial imaging has been established as a reliable detector of myocardial infarction (1-4) and ischemia (5-9). Optimally, we think stress TI-201 imaging should be performed with a 10-in. field-of-view camera or a Targe field-of-view camera with magnification capabilities. Total image acquisition times of less than 3-4 min per image are also desirable. However, this may not be practical yet in all institutions. In order to examine the possibility of shorter image acquisition

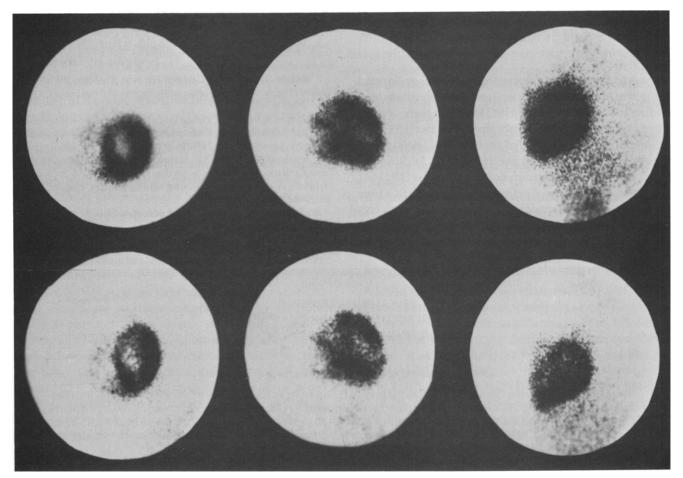

FIG. 1. Images in 45° left anterior oblique, anterior and left lateral projections (L-R) using HSC (top) and HRC (bottom). Perfusion defects using HRC are well defined but loss of definition is apparent when using HSC.

For reprints contact: Gordon E. Wynant, Section of Nuclear Medicine, Harrisburg Hospital, Harrisburg, PA 17101.

time without loss of quality, we performed a comparison study using HSC and HRC collimators.

Methods

Twenty patients had Tl-201 stress/rest myocardial imaging. Each patient had multistage treadmill exercise testing using the Bruce protocol (10). Then 1.8-mCi Tl-201 chloride was injected intravenously 30-60 sec before termination of exercise and imaging was begun within 10 min. Analog images were acquired with a 10-in., $\frac{1}{4}$ -in. thick crystal 37 photomultiplier tube gamma camera (Picker) and digitized by computer (ADAC), using a 256 × 256 byte mode matrix. Six 200,000 count images were obtained in the following order for both the HSC and HRC: 45° left anterior oblique, anterior and left lateral projections.

The HSC physical specifications are 4,000 holes, 3.64cm thick, a hole size of 3.30 mm, and septal thickness of 0.305 mm. The HRC specifications are 18,000 holes, 2.54-cm thick, a hole size of 1.4 mm, and septal thickness of 0.254 mm. The extrinsic bar resolution is 4.5 mm for HSC and 2.4 mm for HRC.

At 3-4 hr after exercise, redistribution imaging was performed using the acquisition format described above.

Results

Because coronary angiography was not performed in some of the patients, the images were interpreted according to the ability of the HSC to define perfusion defects as compared to images obtained with the HRC.

None of the scans indicated that the HSC defined the perfusion defect as well as the HRC (Fig. 1). Scans of 15 patients showed perfusion defects using the HRC but poor definition or loss of definition using the HSC. Five patients had normal myocardial images using both collimators. Average image acquisition time for 200,000 count images was 3.41 min for HSC and 6.08 min for HRC.

We evaluated the ability of the HSC to define myocardial perfusion defects compared to images taken using the HRC in 20 patients. The HSC acquisition time was appreciably shorter; however, the HSC consistently showed degraded definition of myocardial perfusion defects.

References

I. Wackers FJT, Van Der Schoot JB, Sokole EB, et al. Noninvasive visualization of acute myocardial infarction in man with thallium-201. *Br Heart J* 1975; 37: 741-44.

2. Parkey RW, Bonte FJ, Stokely EM, et al. Acute myocardial infarction imaged with 99mTc-stannous pyrophosphate and 201TI: A clinical evaluation. *J Nucl Med* 1976; 17: 771-79.

3. Wackers FJT, Sokole EB, Samson G, et al. Value and limitations of thallium-201 scintigraphy in the acute phase of myocardial infarction. *N Engl J Med* 1976; 295: 1-5.

4. Wackers FJT. Thallium-201 myocardial scintigraphy in acute myocardial infarction and ischemia. Semin Nucl Med 1980; 10: 127-45.

5. Hamilton GW, Trobaugh GB, Ritchie JL, et al. Myocardial imaging with intravenously injected thallium-201 in patients with suspected coronary artery disease: Analysis of technique and correlation with electrocardiographic, coronary anatomic and ventriculographic findings. *Am J Cardiol* 1977; 39: 347-54.

6. Verani MS, Marcus ML, Razzak MA, et al. Sensitivity and specificity of thallium-201 perfusion scintigrams under exercise in the diagnosis of coronary artery disease. *J Nucl Med* 1978; 19: 773-82.

7. Ritchie JL, Albro PC, Caldwell JH, et al. Thallium-201 myocardial imaging: A comparison of the redistribution and rest images. *J Nucl Med* 1979; 20: 477-83.

8. Leppo JA, Scheuer J, Pohost GM, et al. The evaluation of ischemic heart disease thallium-201 with comments on radionuclide angiography. *Semin Nucl Med* 1980; 10: 115–26.

9. Botvinick EH, Dunn RF, Hattner RS, et al. A consideration of factors affecting the diagnostic accuracy of thallium-201 myocardial perfusion scintigraphy in detecting coronary artery disease. *Semin Nucl Med* 1980; 10: 157-67.

10. Bruce RA. Exercise testing of patients with coronary heart disease. Ann Clin Res 1971; 3: 323-32.