Immune Checkpoint Inhibitor-Related Adverse Effects and ¹⁸F-FDG PET/CT Findings

Jan-Henning Schierz¹, Ismet Sarikaya², Uwe Wollina³, Leonore Unger⁴, and Ali Sarikaya⁵

¹Department of Radiology, Municipal Hospital Dresden, Dresden, Germany; ²Department of Nuclear Medicine, Kuwait University Faculty of Medicine, Kuwait; ³Department of Dermatology, Municipal Hospital Dresden, Dresden, Germany; ⁴Department of Rheumatology, Municipal Hospital Dresden, Dresden, Germany; and ⁵Department of Nuclear Medicine, Trakya University Faculty of Medicine, Edirne, Turkey

Immune checkpoint inhibitor (ICI) treatments activate T cells against tumors. Activated T cells attack not only the tumor but also healthy cells, causing an autoimmune reaction in various tissues. These immune-related adverse effects (IRAEs) cause ¹⁸F-FDG uptake in various tissues due to inflammation. It is important to recognize and report these findings on ¹⁸F-FDG PET/CT studies. ¹⁸F-FDG PET helps to determine the presence, location, and severity of IRAEs. In severe cases, ICI treatments are interrupted or suspended and antiinflammatory treatments are started. ¹⁸F-FDG uptake due to IRAEs may mimic metastases or disease progression. Their presence may also help in predicting response to treatment and have prognostic implications. In this review article, we provide basic information about ICI treatments, IRAEs, and ¹⁸F-FDG PET/CT findings.

Key Words: immune checkpoint inhibitor; ¹⁸F-FDG PET/CT; adverse effect; autoimmune

J Nucl Med Technol 2021: 49:324-329

DOI: 10.2967/jnmt.121.262151

Immune checkpoint inhibitor (ICI) treatments have been increasingly used in oncology in the last 10 years. ICI treatments activate T cells against tumors by blocking inhibitory ICI immunoreceptors or their ligands. Activated T cells attack not only the tumor but also healthy and normal cells, causing an autoimmune reaction in various tissues. These immune-related adverse effects (IRAEs) cause increased uptake on ¹⁸F-FDG PET/CT studies due to inflammation in various tissues. ¹⁸F-FDG PET has high sensitivity in detecting inflammation and determining its severity and extent. It is important to recognize and report IRAE-related findings on PET images. On the basis of the severity and extent of IRAEs, physicians interrupt or suspend ICI treatment and start steroid or immunosuppressive treatments. The presence and severity of IRAEs may help to predict response to ICI treatment and may have prognostic value, indicating a more favorable prognosis (1-3). Depending on the location,

particularly in lymph nodes, IRAE-related uptake may mimic metastases or disease progression, and therefore it is important to be aware of these immune-related side effects. In this review article, we will describe first the ICIs, then the mechanism of autoimmune reactions in patients receiving ICI treatment, and finally the 18F-FDG PET/CT findings.

IMMUNE CHECKPOINT INHIBITORS

Immune checkpoints play an important role in immune regulation. There are various checkpoint molecules (immunoreceptors) on T cells, some of them being inhibitory (suppressing the T cells) and some stimulatory (activating the T cells) (4.5). Tumors or antigen-presenting cells (e.g., macrophages or dendritic cells) have various ligands on their surfaces that bind to inhibitory or stimulatory checkpoint receptors on T cells, resulting in activation or suppression of T cells (5). Activated T cells subsequently kill the microorganisms (viruses, bacteria, fungi, and parasites) and tumors but then can also attack healthy cells, resulting in autoimmune diseases. Suppression of T cells prevents autoimmune diseases but results in reduced protection against microorganisms. The tumor microenvironment can also suppress T cells. In normal conditions, inhibitory immune checkpoint immunoreceptors are activated to prevent T cells from attacking normal tissues.

In the last 10 years, various medications (antibodies) have been developed to block (inhibit) inhibitory checkpoint molecules (immunoreceptors or their ligands) in the treatment of tumors and infection. These medications are called immune checkpoint inhibitors (ICIs). Currently approved ICI medications block cytotoxic T-lymphocyteassociated protein 4 (ipilimumab), programmed death receptor 1 (pembrolizumab, nivolumab), or its ligand (atezolizumab, avelumab, durvalumab, and cemiplimab) (4,6). These medications are approved to be used in the treatment of various cancers such as melanoma (ipilimumab, nivolumab, pembrolizumab), non-small cell lung cancer (pembrolizumab, nivolumab), renal cancer (nivolumab, ipilimumab), and bladder cancer (atezolizumab) (4,6).

Inhibition of cytotoxic T-lymphocyte-associated protein 4 and programmed death receptor 1 or its ligand through

Received Feb. 17, 2021; revision accepted May 20, 2021. For correspondence or reprints, contact Ismet Sarikaya (isarikaya99@

Published online July 30, 2021.

COPYRIGHT © 2021 by the Society of Nuclear Medicine and Molecular Imaging.

ICI treatment activates T cells to kill tumor cells but also causes T cells to target healthy tissues, resulting in IRAEs (autoimmune manifestations). They can also cause a flare of prior autoimmune disease. IRAEs are commonly seen in patients receiving ICI treatments and are dependent on dose and type of ICI treatment and various other factors. IRAEs can be clinically evident or silent and can involve any tissues, resulting in such conditions as encephalitis, hypophysitis, thyroiditis, sarcoidlike reactions, pneumonitis, hepatitis, pancreatitis, adrenalitis, colitis, nephritis, arthritis, and skin manifestations. Most fatalities are seen in cases of encephalitis, myocarditis, pneumonitis, and hepatitis (7). IRAEs can be seen a few weeks to months after starting ICI treatment. Clinical, laboratory, radiologic, and ¹⁸F-FDG PET/CT imaging findings can help to diagnose IRAEs. Optimal management of IRAEs varies according to the organ involved and the severity or grade of involvement and includes close monitoring, treatment interruption or suspension, and corticosteroid administration (prednisone or methylprednisolone) (8).

¹⁸F-FDG PET/CT IMAGING

¹⁸F-FDG PET/CT imaging is used to assess the response to ICI treatment in various tumors, particularly melanoma and non–small cell lung cancer. ¹⁸F-FDG PET response patterns in ICI treatment show some atypical patterns different from those seen with other treatments, such as chemotherapy or radiotherapy. This difference occurs because ICI treatments induce an influx of T lymphocytes into the tumor, and these T lymphocytes take up ¹⁸F-FDG and subsequently further increase the metabolic activity of the tumor environment (*9*,10). Immune-related response criteria such as PERCIST or immune RECIST have been established to better assess the response in patients receiving ICI treatments (*11*,12).

¹⁸F-FDG PET–positive IRAEs, such as sarcoidlike syndrome, thyroiditis, hypophysitis, enterocolitis, pancreatitis, hepatitis, pneumonitis, arthritis, enthesitis, and myositis, have been reported in various articles (*13,14*).

¹⁸F-FDG PET is sensitive in detecting early inflammation even before clinical symptoms start and radiologic changes develop (15,16). Cells involved in inflammation actively use glucose, which is the main reason for increased ¹⁸F-FDG uptake at inflammatory sites. In addition, increased blood flow and capillary permeability also contribute to increased ¹⁸F-FDG activity at inflammation sites; this activity is nonspecific and can be seen with any kind of radiotracer. It has been reported that a significant number of patients with PET-detectable IRAEs are asymptomatic (1,17). Early detection of IRAEs allows early management. Their presence may help predict the response to treatment and indicate a more favorable prognosis (1-3). In a study by Sachpekidis et al., in 10% of patients PET/CT showed sarcoidlike lymphadenopathy as a response to treatment, and these patients showed disease control (2). In another study, 9 patients with IRAE findings on PET had a complete response at the final evaluation (1). Patients with PET-detectable IRAEs had a significantly longer progression-free survival than did those without IRAEs on PET (3).

Colitis is one of the most common manifestations of IRAEs. On unenhanced CT as a part of PET/CT, colonic wall thickening and pericolic fat stranding may be seen in association with diffuse or segmental increased ¹⁸F-FDG uptake. ¹⁸F-FDG PET/CT imaging was reported to be more sensitive than CT in the early detection of colitis as a result of ICI treatment (6,17,18). However, ¹⁸F-FDG PET has a low specificity for colitis due to physiologic mucosal, muscular, and luminal activity. In addition, metformin use can induce high bowel activity, and it is recommended that metformin be stopped for 48 h before the ¹⁸F-FDG PET study. Figure 1 shows sagittal ¹⁸F-FDG PET/CT images of a 71-y-old patient with a history of melanoma. PET/CT before treatment did not show abnormal findings in the sigmoid colon, but PET/CT 4 mo after nivolumab treatment

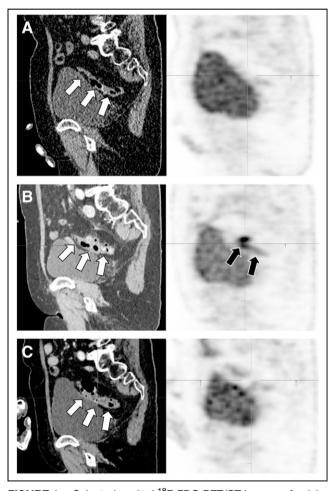

FIGURE 1. Selected sagittal ¹⁸F-FDG PET/CT images of pelvis. Initial scan before treatment shows normal findings in colon (arrows, A), PET/CT scan 4 mo after nivolumab treatment shows colitis in sigmoid colon (arrows, B), and PET/CT scan 6 mo after discontinuation of nivolumab shows significant reduction in sigmoid activity (arrows, C).

showed thickening in the sigmoid wall, with inflamed diverticula and increased uptake without clinical symptoms. PET 6 mo after discontinuation of nivolumab (treatment change to dabrafenib and trametinib because of disease progression) showed only mild thickening in the sigmoid wall as a late inflammatory residue (fatty infiltration) and only mild uptake.

¹⁸F-FDG PET has high sensitivity in detecting rheumatologic manifestations of IRAEs such as arthritis, myositis, tenosynovitis, and polymyalgia rheumatica and in determining their extent and severity. Figure 2 shows serial ¹⁸F-FDG PET total-body images of a 48-y-old patient with a history of melanoma who received various ICI treatments. A PET image after 22 mo of nivolumab treatment showed mildly increased uptake in the left knee and, bilaterally, in the mediastinal and hilar lymph nodes (sarcoidlike). The patient had no clinical symptoms related to these findings. A PET image after 3 mo of treatment with pembrolizumab (change in therapy due to persistent metastasis in the 12th rib) showed diffusely increased metabolic activity in the muscles of the upper and lower extremities, a finding that indicated myositis because it correlated with clinical findings of swollen arms and legs. The PET image also showed interval slight progression in left knee uptake, mildly increased uptake in the right knee and left ankle, and bowel activity, without clinical signs. A PET image after 2 mo of nivolumab treatment showed markedly and diffusely increased bilateral uptake in all joints of upper and lower extremities. Antibody treatment was stopped, and prednisolone treatment was started by the clinician because of the

PET image findings and laboratory and clinical correlation. A PET image 12 mo after stopping nivolumab treatment (steroid treatment stopped 6 mo before PET) showed complete resolution of inflammatory uptake in the joints. No evidence of tumor was seen (complete metabolic response), and the mild sarcoidlike uptake was stable. Figure 3 shows ¹⁸F-FDG PET images after 1 mo and 1 y of nivolumab treatment in a 40-y-old patient with a history of melanoma. Before treatment, there was increased uptake in the bone marrow and mild, diffusely increased uptake in the knees. After treatment, there was increased uptake in the interspinous bursae of the lumbar spine, which was highly suggestive of polymyalgia rheumatica, and there was a further increase in uptake in the knees.

IRAE-related focal areas of uptake or uptake in lymph nodes can mimic metastatic disease or disease progression (19,20). Sarcoidlike reactions may mimic lymph node, lung, and skin metastases. Sarcoidlike reactions are characterized by the presence of noncaseating granulomas. In sarcoidlike reactions, ¹⁸F-FDG PET/CT usually shows bilateral symmetric hypermetabolic mediastinal and hilar lymphadenopathy with or without hypermetabolic focal nodular opacities or consolidations in the lungs. Uptake in the portocaval lymph nodes and subcutaneous hypermetabolic nodules due to noncaseating granulomas may also be seen in sarcoidlike reactions (10,21). Figure 4 shows ¹⁸F-FDG PET images of a 60-y-old patient with melanoma. A PET image for initial staging showed metastatic disease in the lungs, liver, left adrenal, and mesenteric lymph nodes and diffuse uptake in the stomach due to gastritis from Heli-

cobacter pylori. A PET scan 6 mo after nivolumab treatment showed complete metabolic resolution of most lesions, with some residual tumor in the liver and progression of a left adrenal metastasis. New symmetric hypermetabolic lymph nodes in both hila and mediastinum were likely due to a sarcoidlike reaction. A nivolumabinduced flare in gastric uptake was also seen.

IRAE-related thyroiditis might be acute and transient, with biochemically and clinically accompanying thyrotoxicosis, or progressing to hypothyroidism (22). Selected CT images of a 61-y-old patient with melanoma showed reduction in thyroid size 1 y after treatment with nivolumab, as compared with baseline image (Figs. 5A and 5C). A PET image after the start of nivolumab showed diffusely increased uptake in the thyroid gland, with a cold defect in the lower pole of the right lobe corresponding to a nodule seen on CT. The thyroid-stimulating hormone level was

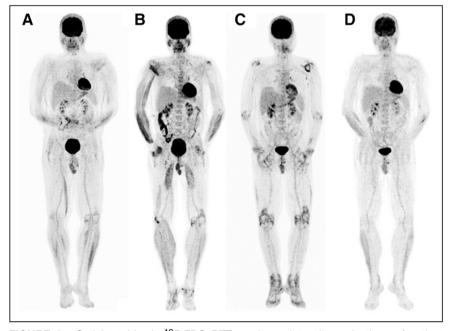

FIGURE 2. Serial total-body ¹⁸F-FDG PET maximum-intensity projections of patient with history of melanoma after treatment with nivolumab (A), pembrolizumab (B), nivolumab (C), and steroids (D). Development, progression, and regression of arthritis are seen, as well as mild sarcoidlike uptake in chest and myositis.

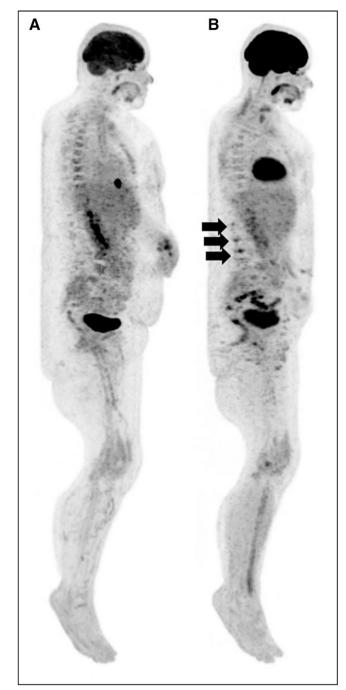

FIGURE 3. Sagittal total-body maximum-intensity-projection ¹⁸F-FDG PET images before (A) and after (B) nivolumab treatment. Increased uptake in lumbar spine is due to bursitis (arrows).

43 mU/L. Figure 6 shows diffusely increased uptake in the thyroid gland in a 65-y-old patient with a history of melanoma who was treated with nivolumab for 20 mo (whole body). Thyroiditis and hypothyroidism were confirmed by laboratory findings, and patient began taking thyroxine. There was also mild diffusely increased uptake in the liver (SUV-mean, 3; SUV_{max}, 5.2; liver-to-blood-pool SUV_{mean} ratio,1.6) and elevated glutamate dehydrogenase and γ -glutamyl transferase levels, indicating hepatitis. Colonic uptake was due to

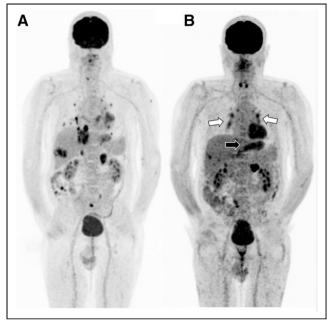

FIGURE 4. Total-body ¹⁸F-FDG PET maximum-intensity-projection images before (A) and after (B) nivolumab treatment in a melanoma case with multiple metastases. Increased bilateral uptake in hilar and mediastinal lymph nodes is due to sarcoidlike reaction (white arrows) and diffuse uptake in the stomach is due to gastritis (black arrow).

metformin use. Because of physiologic uptake in the liver, ¹⁸F-FDG PET may not show early hepatitis; however, in more severe cases it is possible to see diffusely increased hepatic uptake. ICI treatment–related T-cell activation can induce increased uptake in the spleen (reversal in liver-to-spleen uptake ratio), which may interfere with detection of hepatitis on PET images (*10*). However, careful visual assessment and obtaining a liver–to–blood-pool SUV_{mean} ratio can help detect hepatitis in such cases. A normal liver–to–blood-pool SUV_{mean} ratio ranges from 1.3 to 1.4 in various reports (*23*–*25*). Because the SUVs are affected by body weight and various other factors, the liver–to–blood-pool SUV_{mean} ratio is more accurate than SUV_{mean} alone when assessing the metabolic activity of the liver (*25*).

On ¹⁸F-FDG PET scans, the normal pituitary gland may show mild uptake. Prominent uptake in the pituitary gland could be from hypophysitis, but pituitary adenomas or metastasis should be ruled out by a clinical, laboratory, and radiologic assessment. Figure 7 shows increased uptake in the pituitary gland in a 61-y-old patient with a history of melanoma who was treated with nivolumab (pituitary-to-frontal SUV_{max} ratio was 1, as compared with 0.3 in a patient with normal uptake in the pituitary gland). Laboratory values did not show pituitary insufficiency, but MRI after 3 mo of therapy showed a swollen, inhomogeneously enhancing hypophysis with a thickened hypophyseal stalk, indicative of hypophysitis, as compared with pretreatment MRI, which showed a typical flat, homogeneously enhancing hypophysis after contrast administration (*26*).

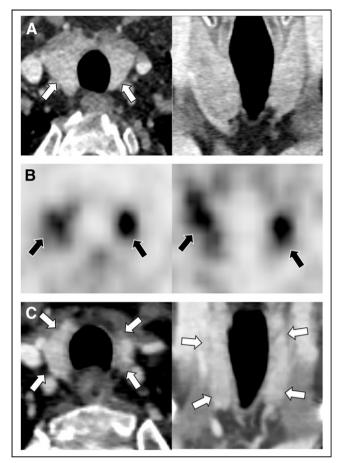

FIGURE 5. Selected transaxial and coronal contrast-enhanced CT images (A and C, before and 1 year after nivolumab treatment, respectively) and PET images (B, with start of nivolumab) in a case with history of melanoma. PET shows diffusely increased uptake in the thyroid due to thyroiditis (arrows), CT shows decrease in thyroid size 1 year after treatment as compared with pretreatment size (arrows pointing to the thyroid gland). Nodule in the right lower lobe is causing cold area on PET.

¹⁸F-FDG PET/CT has a high sensitivity in determining the severity (grade) and extent of inflammation in certain tissues such as joints and colon—information that is important in the management of patients starting steroid treatment and interrupting or suspending ICI treatment. However, care should be taken when assessing inflammation or tumors in patients who are receiving or recently received high-dose steroid treatment, as such treatment may cause a false-negative ¹⁸F-FDG PET result or may underestimate the metabolic activity of inflammation or tumors (*27,28*).

In routine oncologic studies, ¹⁸F-FDG PET imaging cannot accurately assess myocardial inflammation because of various degrees of physiologic myocardial uptake. If there is clinical concern about myocarditis, a cardiac ¹⁸F-FDG PET imaging protocol or cardiac MRI is used to demonstrate myocardial involvement (29,30).

Pelvicalyceal excreted activity may limit evaluation of the kidneys, but in renal involvement, focal or diffuse renal parenchymal ¹⁸F-FDG uptake may be seen in a careful

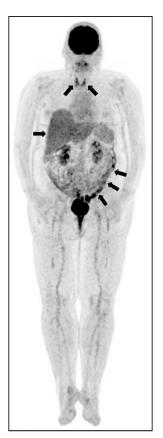

FIGURE 6. Total-body ¹⁸F-FDG PET image after nivolumab treatment shows diffuse uptake in thyroid gland due to thyroiditis (arrows), mild diffuse uptake in liver due to hepatitis (arrow), and diffuse colonic uptake due to metformin use (arrows) in a case with history of melanoma.

assessment of images (31). In addition, delayed PET imaging can help to better assess renal parenchymal involvement.

¹⁸F-FDG PET is also limited in assessing the brain because of physiologic high uptake in the gray matter. In encephalitis,

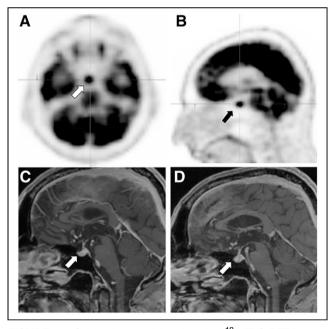

FIGURE 7. Selected transaxial and sagittal ¹⁸F-FDG PET images (A and B) and sagittal MR images (C and D, before and after treatment, respectively) show findings consistent with hypophysitis (arrows).

diffusely decreased and heterogeneous uptake may be seen. In limbic encephalitis, increased uptake may be seen in one or both mesial temporal lobes. PET/MRI or MRI of the brain can further help identify brain involvement; in particular, MRI T2-weighted fluid-attenuated inversion recovery sequences are very sensitive in inflammation (32,33).

Potential skeletal adverse effects related to immune check-point inhibitors have been reported as bone fractures and resorptive or destructive bone lesions due to localized inflammation, such as sterile osteritis, leading to osteoclast activation and bone resorption (*34*). These changes can cause increased uptake in the bones on ¹⁸F-FDG PET, but no cases have yet been reported.

CONCLUSION

ICI treatment-related autoimmune adverse effects are common. It is important to recognize and report findings of IRAE-related adverse effects on ¹⁸F-FDG PET scans.

DISCLOSURE

No potential conflict of interest relevant to this article was reported.

KEY POINTS

QUESTION: What is the importance of recognizing findings of ICI treatment–related adverse effects on ¹⁸F-FDG PET scans?

PERTINENT FINDINGS: IRAEs are commonly seen in patients receiving ICI treatments and cause increased uptake in various tissues on ¹⁸F-FDG PET studies.

IMPLICATIONS FOR PATIENT CARE: Recognizing IRAEs on PET scan is important, as their presence and severity alert physicians to the need to interrupt or suspend ICI treatment and start antiinflammatory treatment. Their presence may also help in predicting the response to treatment. Being aware of IRAE-related uptake on ¹⁸F-FDG PET scans also prevents false-positive results for metastasis or disease progression.

REFERENCES

- Nobashi T, Baratto L, Reddy SA, et al. Predicting response to immunotherapy by evaluating tumors, lymphoid cell-rich organs, and immune-related adverse events using FDG-PET/CT. Clin Nucl Med. 2019;44:e272–e279.
- Sachpekidis C, Larribère L, Kopp-Schneider A, Hassel JC, Dimitrakopoulou-Strauss A. Can benign lymphoid tissue changes in ¹⁸F-FDG PET/CT predict response to immunotherapy in metastatic melanoma? *Cancer Immunol Immunother*. 2019;68:297–303.
- Sachpekidis C, Kopp-Schneider A, Hakim-Meibodi L, Dimitrakopoulou-Strauss A, Hassel JC. ¹⁸F-FDG PET/CT longitudinal studies in patients with advanced metastatic melanoma for response evaluation of combination treatment with vemurafenib and ipilimumab. *Melanoma Res.* 2019;29:178–186.
- Dyck L, Mills KHG. Immune checkpoints and their inhibition in cancer and infectious diseases. Eur J Immunol. 2017;47:765

 –779.
- He X, Xu C. Immune checkpoint signaling and cancer immunotherapy. Cell Res. 2020;30:660–669.
- Vani V, Regge D, Cappello G, Gabelloni M, Neri E. Imaging of adverse events related to checkpoint inhibitor therapy. *Diagnostics (Basel)*. 2020;10:216.
- Martins F, Sofiya L, Sykiotis GP, et al. Adverse effects of immune-checkpoint inhibitors: epidemiology, management and surveillance. Nat Rev Clin Oncol. 2019; 16:563–580.

- Rudzki JD. Management of adverse events related to checkpoint inhibition therapy. Memo. 2018:11:132–137.
- Decazes P, Bohn P. Immunotherapy by immune checkpoint inhibitors and nuclear medicine imaging: current and future applications. *Cancers (Basel)*. 2020;12:371.
- Prigent K, Aide N. ¹⁸F-fludeoxyglucose PET/computed tomography for assessing tumor response to immunotherapy and detecting immune-related side effects: a checklist for the PET reader. PET Clin. 2020;15:1–10.
- Aide N, Hicks RJ, Le Tourneau C, Lheureux S, Fanti S, Lopci E. FDG PET/CT for assessing tumour response to immunotherapy: report on the EANM symposium on immune modulation and recent review of the literature. Eur J Nucl Med Mol Imaging. 2019;46:238–250.
- Dimitrakopoulou-Strauss A. Monitoring of patients with metastatic melanoma treated with immune checkpoint inhibitors using PET-CT. Cancer Immunol Immunother. 2019;68:813–822.
- Mekki A, Dercle L, Lichtenstein PH, et al. Detection of immune-related adverse events by medical imaging in patients treated with anti-programmed cell death 1. Eur J Cancer. 2018;96:91–104.
- Iravani A, Hicks RJ. Pitfalls and immune-related adverse events. In: Lopci, E., Fanti, S., eds. Atlas of Response to Immunotherapy. Springer; 2020:101–115.
- Signore A, Anzola KL, Auletta S, et al. Current status of molecular imaging in inflammatory and autoimmune disorders. Curr Pharm Des. 2018;24:743–753.
- Sollini M, Lauri C, Boni R, Lazzeri E, Erba PA, Signore A. Current status of molecular imaging in infections. Curr Pharm Des. 2018;24:754–771.
- Lang N, Dick J, Slynko A, et al. Clinical significance of signs of autoimmune colitis in ¹⁸F-fluorodeoxyglucose positron emission tomography-computed tomography of 100 stage-IV melanoma patients. *Immunotherapy*. 2019;11:667–676.
- Bronstein Y, Ng CS, Hwu P, Hwu WJ. Radiologic manifestations of immunerelated adverse events in patients with metastatic melanoma undergoing anti-CTLA-4 antibody therapy. AJR. 2011;197:W992–W1000.
- Das JP, Halpenny D, Do RK, Ulaner GA. Focal immunotherapy-induced pancreatitis mimicking metastasis on FDG PET/CT. Clin Nucl Med. 2019;44:836–837.
- Jespersen H, Bjursten S, Ny L, Levin M. Checkpoint inhibitor-induced sarcoid reaction mimicking bone metastases. *Lancet Oncol.* 2018;19:e327.
- Cheshire SC, Board RE, Lewis AR, Gudur LD, Dobson MJ. Pembrolizumabinduced sarcoid-like reactions during treatment of metastatic melanoma. *Radiology*. 2018;289:564–567.
- Delivanis DA, Gustafson MP, Bornschlegl S, et al. Pembrolizumab-induced thyroiditis: comprehensive clinical review and insights into underlying involved mechanisms. J Clin Endocrinol Metab. 2017;102:2770–2780.
- 23. Chiaravalloti A, Danieli R, Abbatiello P, et al. Factors affecting intrapatient liver and mediastinal blood pool ¹⁸F-FDG standardized uptake value changes during ABVD chemotherapy in Hodgkin's lymphoma. Eur J Nucl Med Mol Imaging. 2014;41:1123–1132.
- Boktor RR, Walker G, Stacey R, Gledhill S, Pitman AG. Reference range for intrapatient variability in blood-pool and liver SUV for ¹⁸F-FDG PET. J Nucl Med. 2013:54:677–682.
- Sarikaya I, Albatineh AN, Sarikaya A. Revisiting weight-normalized SUV and lean-body-mass-normalized SUV in PET studies. J Nucl Med Technol. 2020;48: 163–167.
- Caranci F, Leone G, Ponsiglione A, et al. Imaging findings in hypophysitis: a review. Radiol Med (Torino). 2020;125:319–328.
- Delbeke D, Coleman RE, Guiberteau MJ, et al. Procedure guideline for tumor imaging with ¹⁸F-FDG PET/CT 1.0. J Nucl Med. 2006;47:885–895.
- van der Geest KSM, Treglia G, Glaudemans AWJM, et al. Diagnostic value of (¹⁸F)FDG-PET/CT in polymyalgia rheumatica: a systematic review and metaanalysis. Eur J Nucl Med Mol Imaging. 2021;48:1876–1889.
- Dweck MR, Abgral R, Trivieri MG, et al. Hybrid magnetic resonance imaging and positron emission tomography with fluorodeoxyglucose to diagnose active cardiac sarcoidosis. *JACC Cardiovasc Imaging*. 2018;11:94–107.
- Chen W, Jeudy J. Assessment of myocarditis: cardiac MR, PET/CT, or PET/MR? Curr Cardiol Rep. 2019;21:76.
- Alessandrino F, Sahu S, Nishino M, et al. Frequency and imaging features of abdominal immune-related adverse events in metastatic lung cancer patients treated with PD-1 inhibitor. *Abdom Radiol (NY)*. 2019;44:1917–1927.
- Galmiche S, Lheure C, Kramkimel N, et al. Encephalitis induced by immune checkpoint inhibitors in metastatic melanoma: a monocentric retrospective study. *J Eur Acad Dermatol Venereol*. 2019;33:e440–e443.
- Larkin J, Chmielowski B, Lao CD, et al. Neurologic serious adverse events associated with nivolumab plus ipilimumab or nivolumab alone in advanced melanoma, including a case series of encephalitis. *Oncologist*. 2017;22:709–718.
- Moseley KF, Naidoo J, Bingham CO, et al. Immune-related adverse events with immune checkpoint inhibitors affecting the skeleton: a seminal case series. *J Immunother Cancer*. 2018;6:104.